

ISSN No: 2319-5886

International Journal of Medical Research & Health Sciences, 2021, 10(6): 111-117

Sub-Acute Thyroiditis-Presenting as Pyrexia of Unknown Origin-A Case Series

Nitin Damsadekar^{1*} and Swati Varshney²

¹Department of Internal Medicine, Base Hospital, Tezpur, Assam, India ²Department of Hospital Administration, Armed Forces Medical College, Pune, India Corresponding e-mail: <u>nitindams@gmail.com</u>

ABSTRACT

The differential diagnosis for Pyrexia of Unknown Origin (PUO) remains extensive. The most common PUO categories are infectious, neoplastic, rheumatic, and inflammatory. It is important to remember that PUO is far more often caused by an atypical presentation of a rather common disease than by a very rare disease. We report a series of cases of patients with subacute thyroiditis presenting as PUO. **Discussion/Conclusion:** All reported cases of PUO had similar findings in each of the patients, well-documented as subacute thyroiditis. Sub-acute thyroiditis should be considered in the diagnostic workup of PUO even in the absence of overt toxic symptoms of thyroid hormone excess. Early recognition and timely anti-inflammatory therapy may help in successful management.

Keywords: PUO, Thyroiditis, Pet-Scan, Thyroid function test

Abbreviations: FNAC: Fine Needle Aspiration Cytology, PUO: Pyrexia of Unknown Origin, CSF: Cerebrospinal Fluid, FDG: Fluorodeoxyglucose, BP: Blood Pressure

INTRODUCTION

Pyrexia of Unknown Origin (PUO) was originally defined by Petersdorf and Beeson in 1961 as illness of >3 weeks' duration with fever \geq 38.3°C (101°F) on two or more occasions and an uncertain diagnosis despite 1 week of inpatient evaluation [1]. It was further modified by the exclusion of immuno-compromised patients; whose workup requires an entirely different diagnostic and therapeutic approach. The differential diagnosis for Pyrexia of unknown origin remains extensive. The most common PUO categories are infectious, neoplastic, rheumatic, and inflammatory [2]. It is important to remember that PUO is far more often caused by an atypical presentation of a rather common disease than by a very rare disease. Fever may accompany several endocrine diseases [3]. These endocrine causes of PUO may be rare. The most common endocrine disorder presenting as PUO is sub-acute thyroiditis [4].

CASE SERIES

Case 1

A 54 yrs. old male, with no previous comorbidities, was hospitalized with a complaint of low-grade evening rise of temperature associated with malaise, headache, arthralgia, and night sweats for 2 weeks. Before hospitalization he was treated with antipyretics, however, he remained febrile. There was no history of upper or lower respiratory tract symptoms nor any history of vomiting, visual disturbance, seizures, or weakness of any limb.

The results of the general physical examination were unremarkable. During the hospital stay his temperature showed an intermittent pattern with low-grade fever and tachycardia. There was no tenderness, enlargement over the neck, or any lymph node swelling. The patient did not show any signs of thyrotoxicosis. Chest radiography was normal. He was given a full course of tab chloroquine and empirical broad-spectrum antibiotics for 7 days. Lab finding was as per Table 1.

Lab investigation	Result
CBC/LFT/RFT	Normal
PBS for MP/Dengue Serology	Negative
CRP	Positive
Blood/Urine Culture × 3 samples	No Growth
HbsAg/Anti HCV/HIV	Negative
USG Abdomen	Grade I Hepatic steatosis
CECT Chest+Abdomen+Pelvis	Normal Scan

Table 1 Case 1: Lab findings

He continued to be febrile with persistent headaches. In view of which CSF examination was done wherein CSFcytology/biochemistry/ADA/culture showed normal results.

To investigate persistent tachycardia, thyroid function tests were done which revealed elevated Serum T3, T4 levels with suppressed TSH as shown in Table 2. Thyroid Peroxidase Antibodies (Anti-TPO) were raised. Ultrasonography Neck showed a single nodule in each of the left and right lobes of the thyroid gland with no enlargement.

Table 2 Case 1: Thyroid function tests

	Test result	Normal value
Т3	3.32 nmol/L	1.2 nmol/L-2.8 nmol/L
T4	210.82 nmol/L	59.13 nmol/L-168.2 nmol/L
TSH	0.08 µIU/ml	0.17 nmol/L-4.05 μIU/ml

Fine Needle Aspiration (FNAC) of thyroid gland nodule was done which was suggestive of granulomatous thyroiditis. Slide as seen in Figure 1.

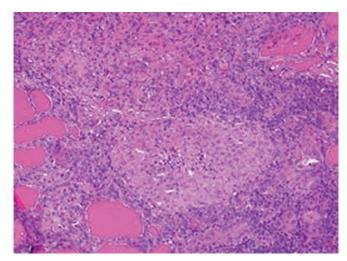

Figure 1 FNAC of thyroid nodule Case 1; Description: Moderately cellular smear shows the presence of occasional epithelioid granuloma, few multinucleated giant cells along with follicular epithelial cell clusters in the hemorrhagic background; suggestive of Granulomatous thyroiditis

A thyroid scan with technetium-99 m pertechnetate revealed thyroid lobes with mild, heterogeneous uptake. Thyroid tracer uptake-0.5% (normal range 0.5% to 3.0%)-low borderline uptake-likely resolving phase of thyroiditis as shown in Figure 2.

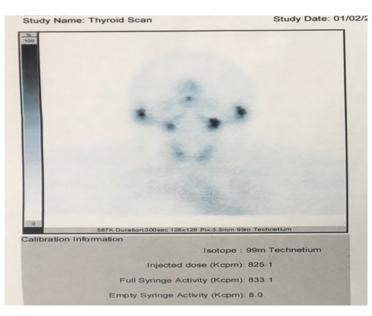

Figure 2: Tc99 scan; Anterior view of thyroid scan (with technetium-99 m-pertechnetate) shows a thyroid tracer uptake-0.5%; (normal range 0.5% to 3.0%)

Based on the above descriptive evidence, a diagnosis of subacute thyroiditis was made. The patient has then treated with Tab Naproxen 500 mg twice a day for 10 days. The patient gradually responded to non-steroidal anti-inflammatory drugs and was discharged after 72 hours of being afebrile.

Case 2

A 61 yrs. old male, known case of frontal lobe meningioma (operated), dyslipidemia, Type II Diabetes Mellitus and hypertension was admitted with low-grade fever associated with chills and drenching night sweats of 3 weeks' duration. He also gave a history of anorexia with a weight loss of 3 kg within the last 3 months. No history of cough/ running nose or pain abdomen/nausea/vomiting.

On Examination

The patient was conscious, well oriented, Temp-102°F, P-98 beats/min, BP-120/70 mm Hg, RR-20 breaths/min. No pallor, icterus, cyanosis, lymphadenopathy, or clubbing was noted.

There was no tenderness or enlargement of the thyroid gland or any other lymph node. There were no signs of thyrotoxicosis. Lab findings were as per Table 3. Thyroid function tests for the patient were as per Table 4. Chest radiography showed normal findings.

Lab investigation	Result	
CBC/LFT/RFT	Normal	
PBS for MP/Dengue Serology	Negative	
CRP	Positive (87.40 mg/L)	
ESR	14 mm	
Blood/Urine Culture × 3 samples	No Growth	
Widal Test/Leptospira IgG/IgM/Leishmania Ab	Negative	
ANA by IF	1+(nuclear fine speckled)	
Tumor marker	Negative	
HbsAg/Anti HCV/HIV	Negative	
USG Abdomen	Grade I Hepatic steatosis	

Table 3 Case 2: Lab findings

	Test result	Normal value
Free T3	4.87 pg/ml	2.4 pg/ml-4.2 pg/ml
Free T4	2.84 ng/ml	0.8 ng/ml-1.7 ng/ml
TSH	0.04 µIU/ml	0.5 µIU/ml-6.5 µIU/ml

Table 4	Case 2:	Thyroid	function	tests
---------	---------	---------	----------	-------

The patient underwent Contrast-Enhanced Computed Tomography (CECT) scanning of chest, abdomen, and pelvis which showed subtle centrilobular emphysematous changes with sub centimetric mediastinal lymph nodes. Wholebody PET-CT revealed diffused increased trace uptake in bilateral thyroid glands, Standardized Uptake Value (SUV)-6.83 suggestive of thyroiditis. To confirm, a thyroid scan was done; there was overall thyroid trace uptake in thyroid bed-0.3% which is suggestive of subacute thyroiditis (Figure 3).

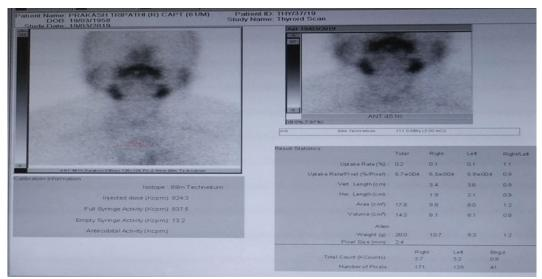

Figure 3 Tc⁹⁹ scan Case 2; Anterior view of thyroid scan (with technetium-99 m-pertechnate) shows a thyroid tracer uptake-0.3%; (normal range 0.5% to 3.0%)

Based on the above descriptive evidence, the diagnosis of subacute thyroiditis was made. The patient gradually responded to non-steroidal anti-inflammatory drugs. The patient was followed up on an OPD basis and became symptom-free after 04 weeks of treatment with NSAIDs (Tab Naproxen 500mg twice a day).

Case 3

55 yrs. old female, known case of hypertension, hypothyroidism, and obstructive sleep apnea presented with a history of low-grade fever associated with night sweats for 3 months. She also gave a history of pain in the neck, more so left-sided while speaking or during deglutition. She did not give any h/o cough with expectoration/dyspnea. There was no h/o dysuria. She had been taking over-the-counter medicines for the last 3 months whose description was not available.

On Examination

The patient was conscious, well oriented, Temp-99.2°F, Pulse-84 beats/min, BP-126/70 mm Hg, Respiratory Rate-20 breaths/min. No pallor, icterus, cyanosis, lymphadenopathy, or clubbing was noted. There was no enlargement or tenderness of the thyroid gland or any lymph node. There were no signs of thyrotoxicosis. The results of the physical examination were unremarkable. Lab findings are shown in Table 5. Chest radiography showed normal findings.

She was given a full course of tab chloroquine.

Table 5 Case 3: Lab findings

Lab investigation	Result
CBC/LFT/RFT	Normal
PBS for MP/Dengue Serology	Negative
CRP	Negative
ESR	Normal
Blood/ Urine Culture × 3 samples	No Growth
Widal Test/Leptospira IgG/IgM/Leishmania Ab	Negative
ANA by IF	Negative
Tumor marker	Negative
HbsAg/Anti HCV/HIV	Negative
USG Abdomen	Normal

Thyroid function tests for this patient are as under in Table 6.

Table 6 Case 3: Thyroid function tests

	Test result	Normal value
Т3	1.20 ng/ml	0.40 ng/ml-1.82 ng/ml
Τ4	10.37 µg/dl	6.09 μg/dl-12.23 μg/dl
TSH	6.27 μIU/ml	0.3 μIU/ml-5.6 μIU/ml

Anti-thyroglobulin antibody-184.20 IU/ml (N<60.0)

Anti-thyroid peroxidase antibody-641.70 IU/mL (N<60.0)

18 FDG Whole-body PET Scan showed diffuse FDG uptake in both lobes of the thyroid. Heterogenous FDG uptake was also noted in the vulva and perineum-likely local inflammatory/infective etiology.

Thyroid scan with technetium-99 m pertechnetate thyroid scan revealed thyroid lobes with mild, heterogeneous uptake-0.2% (normal range 0.5% to 3.0%), however, could be erroneous given exogenous administration of Tab Eltroxin as shown in Figure 4.

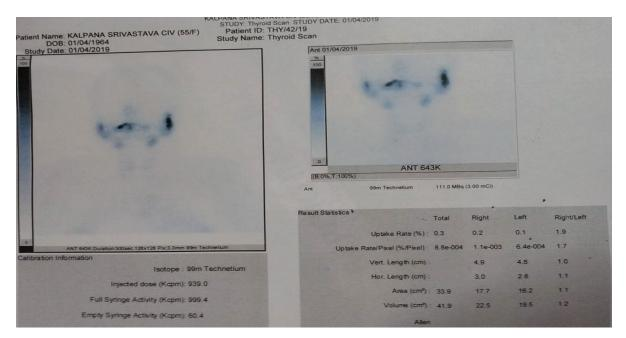

Figure 4 Anterior view of thyroid scan (with technetium-99 m-pertechnetate) shows a thyroid tracer uptake-0.2%; (normal range 0.5% to 3.0%)

In absence of any other etiology of pyrexia, she was treated with non-steroidal anti-inflammatory drugs (Tab Naproxen 500 mg for 14 days) and had gradual remission of symptoms.

DISCUSSION

In this series of cases, after extensive investigation of Pyrexia of unknown origin, a final diagnosis of subacute thyroiditis was made in all the cases. The most common disease we come across in such cases is Tuberculosis. Thus, it is not infrequent a diagnostic dilemma for clinicians which often requires extensive diagnostic evaluation.

A large group of endocrine and metabolic diseases is mentioned among which less common causes of PUO, include thyroiditis, hyperthyroidism, Addison's disease, and Fabry's disease [5].

A review of the literature revealed that thyroiditis manifesting as PUO could be possible without anterior neck pain or symptoms of thyrotoxicosis, while typical features of thyroiditis are the gradual appearance of pain in the region of the thyroid gland and symptomatic thyrotoxicosis [6]. A low-grade fever is reported in a small percentage [7].

Sub-acute thyroiditis (also termed granulomatous, giant cell, or de Quervain thyroiditis) is thought to be caused directly or indirectly by a viral infection of the thyroid gland and often follows with upper respiratory illness. Mumps virus has been implicated in some cases while coxsackie virus, influenza virus, echovirus, and adenoviruses may also be the etiologic agents [8].

Raised ESR is a common finding in subacute thyroiditis [9]. High CRP can also be seen in subacute thyroiditis [10]. Our patients had high CRP. Positive TPO antibodies are present transiently during the active phase of the disease although some patients may retain evidence of thyroid autoimmunity for many years. The disease usually subsides within few months leaving no residual deficiency of thyroid function in 90% of patients. In a rare case, the disease smolders, with repeated exacerbations over many months, hypothyroidism sometimes being the final result. In mild cases, aspirin or nonsteroidal anti-inflammatory drugs or cyclooxygenase 2 inhibitor may control the symptoms. With more severe pain, glucocorticoids are the only solution for extreme discomfort.

CONCLUSION

To conclude, although thyroid disorders are not a common cause of PUO, initial workup should include thyroid function tests even if it is not suggestive of hyperthyroidism. In our series, two patients reported experiencing drenching night sweats, which is an unusual feature.

Thyroiditis should be included in the differential diagnosis when an exhaustive investigation does not reveal any cause of fever and prolonged NSAIDs therapy to be the mainstay of treatment.

DECLARATIONS

Conflicts of Interest

The authors declared no potential conflicts of interest concerning the research, authorship, and/or publication of this article.

Ethical Approval

Ethical approval was not obtained for the publication of this case report as this does not involve sharing of personal details and photographs of patients.

Consent

Written informed consent was obtained from all patients for publication of this case series.

REFERENCES

- [1] Fauci, Anthony S. "Harrison's principles of internal medicine." McGraw-Hill Education, 2015.
- [2] Cunha, Burke A. "Fever of unknown origin: Clinical overview of classic and current concepts." *Infectious Disease Clinics of North America*, Vol. 21, No. 4, 2007, pp. 867-915.

- [3] Pinchera, Aldo, and Xavier Y. Bertagna. "Endocrinology and metabolism." McGraw-Hill, 2001.
- [4] Hoffman, H. S. "Subacute thyroiditis as fever of unknown origin." *Connecticut Medicine*, Vol. 60, No. 7, 1996, pp. 438-39.
- [5] Sniezek, Joseph C., and Thomas B. Francis. "Inflammatory thyroid disorders." Otolaryngologic Clinics of North America, Vol. 36, No. 1, 2003, pp. 55-71.
- [6] Desailloud, Rachel, and Didier Hober. "Viruses and thyroiditis: An update." Virology Journal, Vol. 6, No. 1, 2009, pp. 1-14.
- [7] Alfadda, Assim A., et al. "Subacute thyroiditis: Clinical presentation and long term outcome." *International Journal of Endocrinology*, Vol. 2014, 2014.
- [8] Rizzo, L. F., Daniela L. Mana, and Oscar D. Bruno. "Non-autoimmune thyroiditis." *Medicina*, Vol. 74, No. 6, 2014, pp. 481-92.
- [9] Intenzo, CHARLES M., et al. "Clinical, laboratory, and scintigraphic manifestations of subacute and chronic thyroiditis." *Clinical Nuclear Medicine*, Vol. 18, No. 4, 1993, pp. 302-06.
- [10] Pearce, Elizabeth N., et al. "The prevalence of elevated serum C-reactive protein levels in inflammatory and noninflammatory thyroid disease." *Thyroid*, Vol. 13, No. 7, 2003, pp. 643-48.